



# PHARMACY – INEGRATED ACADEMIC STUDIES

FIRST YEAR

2023/2024

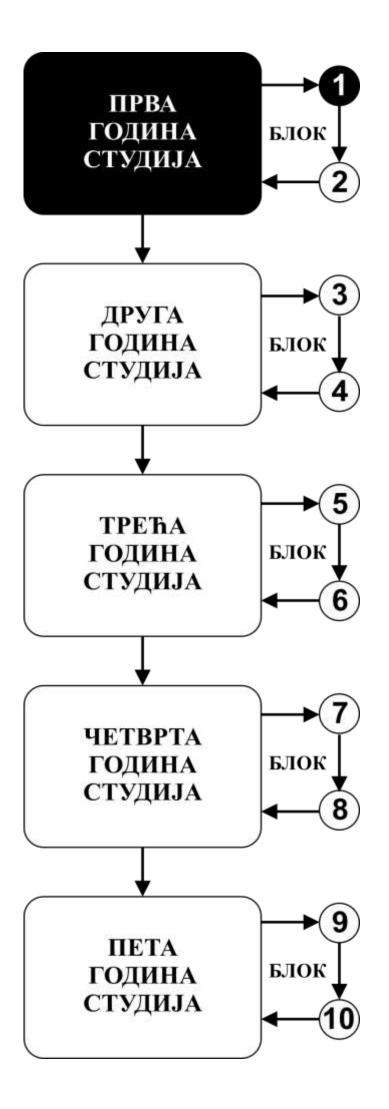

Course title:

# FUNDAMENTALS OF HUMAN MORPHOLOGY

•

ECTS: 6

Number of active teaching hours (weekly): 4 (2 lectures teaching classes, 2 practical classes)

# **TEACHERS AND ASSOCIATES:**

РБ	First name and surname	Email	Academic title
1.	Ivana Živanović-Mačužić	ivanaanatom@yahoo.com	Full Professor
2.	Irena Tanasković	irena.vuk@gmail.com	Full Professor
3.	Maja Vulović	maja@medf.kg.ac.rs	Full Professor
4.	Zoran Milosavljević	zormil67@medf.kg.ac.rs	Full Professor
5.	Maja Sazdanović	sazdanovicm@gmail.com	Associate Professor
6.	Nemanja Jovičić	nemanjajovicic.kg@gmail.com	Associate Professor
7.	Jelena Milovianović	jelenamilovanovic205@gmail.com	Associate Professor
8.	Predrag Sazdanović	predrag.sazdanovic@gmail.com	Assistant Professor
9.	Marina Miletić-Kovačević	marina84kv@gmail.com	Assistant Professor
10.	Miloš Stepović	stepovicmilos@yahoo.com	Teaching fellow with PhD
11.	Vesna Rosić	vecanesic@yahoo.com	Associate
12.	Kristijan Jovanović	kralj100@yahoo.com	Teaching assistant
13.	Ivona Bankovič	ivbankovic1@gmail.com	Teaching assistant
14.	Melanija Tepavčević	melanijatepavcevic@yahoo.com	Teaching assistant

# **COURSE STRUCTURE:**

Module	Name of the course module	Weeks	Teaching Lectures (weekly)	Practice (weekly)	Teacher – in charge
1.	Human anatomy	8	2	2	Prof. dr Ivana Živanović-Mačužić
2.	Tissues and organs	7	2	2	Prof. dr Zoran Milosavljević
					Σ30+30=60

# **Examination Methods:**

By fulfilling the pre-exam obligations and taking the oral exam, the student can achieve a maximum of 100 points. The final grade is determined on the basis of the number of earned points, which could be earned in the following ways:

**PRE-EXAM OBLIGATIONS:** The student can earn up to 30 points through regular attendance at teaching lectures and practical classes and activity during the practical classes. At each practical class, the student can earn 0-2 points, in accordance with the demonstrated knowledge.

**FINAL EXAM**: The final exam is in the form of oral exam, which is organized within the exam terms (dates), and includes total teaching material. In this way a student can earn up to 70 points in accordance with the demonstrated knowledge.

Determination of final		The maximal number of points			
	grade	Pre-exam obligations	Oral exam	Σ	
1	Human anatomy	16		16	
2	Tissues and organs	14		14	
			70	70	
	Σ	30	70	100	

#### **Determination of final grade:**

To pass the exam, the student must earn the minimum of 51 total points and to fulfill the following: 1. to earn more than 50% points during the pre-exam obligations

2. to pass the oral exam

### Grading system

Final grade	Total number of points Points grade	Description
10	91 - 100	Excellent
9	81-90	Exceptionally good
8	71 - 80	Very good
7	61 – 70	Good
6	51 - 60	Passing
5	< 51	Falling

# LITERATURE:

Module	The title of textbook	Authors	Publisher	Library of faculty
Human Anatomy	Human Anatomy and Physiology: For Undergraduate Students of Pharmacy, Nursing, Physiotherapy and Other Paramedical Sciences	Vipula, Atula	LaxmiPublication, 3rd edition, 2018	
	NMS Histology 3rd Edition	Henrikson, Ray C. Gordon I. Kaye, Mazurkiewicz, Joseph E.	Williams & Wilkins; 3rd edition (July 1, 1997)	
Tissues and organs	Junqueria's Basic Histology: Text and Atlas	Anthony L. Mescher	15 <sup>th</sup> edition (international edition), McGraw Hill, 2018	
	<u>.</u>			

# **Program of lectures and practical classes:**

# THE FIRST MODULE: THE HUMAN ANATOMY

## <u>WEEK – 1</u>:

### LOCOMOTOR SYSTEM. OSTELOGY AND ARTHROLOGY

Teaching lectures (2 classes)	Practical classes (2 classes)
Introduction to human anatomy	The bones of scull and face
The anatomical terminology (nomenclature)	The bones of trunk
The bones of scull and face	The bones of upper extremity
The bones of trunk	The bones of lower extremity
The bones of upper extremity	Articulations of the head and neck
The bones of lower extremity	Articulations of vertebral (spinal) column
Articulations of the head and neck	Articulations of upper extremity
Articulations of vertebral (spinal) column	Articulations of lower extremity
Articulations of upper extremity	
Articulations of lower extremity	- Weekly exam (activity during practical class)

<u>WEEK – 2</u>:

### LOCOMOTOR SYSTEM. MUSCULATURE

Teaching lectures (2 classes)	Practical classes (2 classes)
The muscles of the head	The muscles of the head
The muscles of the neck	The muscles of the neck
The muscles of trunk	The muscles of trunk
The muscles of the upper extremity	The muscles of the upper extremity
The muscles of the lower extremity	The muscles of the lower extremity
	- Weekly exam (activity during practical class)

### <u>WEEK – 3</u>:

# THE RESPIRATORY SYSTEM (SYSTEMA RESPIRATORIUM)

Teaching lectures (2 classes)	Practical classes (2 classes)
Nasal cavity (Cavitas nasi)	Nasal cavity (Cavitas nasi)
Paranasal sinuses (Sinus paranasales)	Paranasal sinuses (Sinus paranasales)
Oral cavity (Cavitas oris)	Oral cavity (Cavitas oris)
Pharynx (Throat) (Pharynx)	Pharynx (Throat) (Pharynx)
Larynx (Larynx)	Larynx (Larynx)
Trachea (windpipe) (Trachea)	Trachea (windpipe) (Trachea)
Principal bronchi (bronchi principales)	Principal bronchi (bronchi principales)
Lungs (Pulmones) and pleura	Lungs (Pulmones) and pleura

- Weekly exam (activity during practical class)

## <u>WEEK – 4</u>:

## THE CARDIOVASCULAR SYSTEM (SYSTEMA CARDIOVASCULARE)

Teaching lectures (2 classes)	Practical classes (2 classes)
The hart (Cor)	The hart (Cor)
Pericardial sac (Pericardium)	Pericardial sac (Pericardium)
The system of arterial blood vessels	The system of arterial blood vessels
Pulmonary trunk (Truncus pulmonalis)	Pulmonary trunk (Truncus pulmonalis)
Аорта (Aorta), ascending aorta (aorta ascendens),	Aopta (Aorta), ascending aorta (aorta ascendens),
aortic arch (arcus aortae)	aortic arch (arcus aortae)
Descending thoracic aorta (Pars thoracica aortae)	Descending thoracic aorta (Pars thoracica aortae)
Descending abdominal aorta (Pars abdominalis aortae)	Descending abdominal aorta (Pars abdominalis aortae)
Common iliac artery (A. illiaca communis))	Common iliac artery (A. illiaca communis))
The system of venous blood vessels	The system of venous blood vessels
The pulmonary veins (Vv. pulmonales)	The pulmonary veins (Vv. pulmonales)
The system of superior vena cava	The system of superior vena cava
The system of inferior vena cava	The system of inferior vena cava
The portal vain (V. portae)	The portal vain (V. portae)
The lymphatic system	The lymphatic system
Lymphatic vessels	Lymphatic vessels
Lymph nodes (Nodi lymphoidei)	Lymph nodes (Nodi lymphoidei)
Tonsils (Tonsilae)	Tonsils (Tonsilae)
Thymus (Thymus)	Thymus (Thymus)
Spleen (Splen s. Lien)	Spleen (Splen s. Lien)
	- Weekly exam (activity during practical class)

### <u>WEEK – 5</u>:

## THE DIGESTIVE SYSTEM (APPARATUS DIGESTORIUS)

Teaching lectures (2 classes)	Practical classes (2 classes)
Oral cavity (Cavitas oris)	Oral cavity (Cavitas oris)
Teeth (Dentes)	Teeth (Dentes)
The tongue (Lingua)	The tong (Lingua)
Salivary glands (Glandulae salivariae)	Salivary glands (Glandulae salivariae)
Pharynx (Throat) (Pharynx)	Pharynx (Throat) (Pharynx)
Esophagus (gullet) (Esophagus)	Esophagus (gullet) (Esophagus)
Abdominal cavity (Cavitaas abdominalis)	Abdominal cavity (Cavitaas abdominalis)
Peritoneum (Peritoneum)	Peritoneum (Peritoneum)
Stomach (Gaster)	Stomach (Gaster)
Small Intestine (Intestinum tenue)	Small Intestine (Intestinum tenue)
Large intestine (Intestinum crissum)	Large intestine (Intestinum crissum)
Liver (Hepar)	Liver (Hepar)
Gallbladder and bile ducts	Gallbladder and bile ducts
Pancreas (Pancreas)	Pancreas (Pancreas)

- Weekly exam (activity during practical class)

#### THE URINARY SYSTEM (SYSTEMA URINARIA) THE MALE AND FEMALE GENITAL SYSTEM (SYSTEMA GENITALIA MASCULINA ET FEMININA)

	ININA)
Teaching lectures (2 classes)	Practical classes (2 classes)
The kidney (Ren)	The kidney (Ren)
Urinary ducts	Urinary ducts
Urinary bladder (Vesica urinaria)	Urinary bladder (Vesica urinaria)
Urethra (Urethra)	Urethra (Urethra)
Male genital organs:	Male genital organs:
* Internal male reproductive organs:	* Internal male reproductive organs:
- Testicles (Testis)	- Testicles (Testis)
- Epididymis (Epididymis)	- Epididymis (Epididymis)
- Vas deferens (Ductus deferens)	- Vas deferens (Ductus deferens)
- Ejaculatory ducts (Ductus ejaculatorius)	- Ejaculatory ducts (Ductus ejaculatorius)
- Seminal vesicles (Vesicula seminalis)	- Seminal vesicles (Vesicula seminalis)
- Prostate gland (Prostata)	- Prostate gland (Prostata)
- Bulbourethral glands (Glandulae	- Bulbourethral glands (Glandulae
bulbourethrales)	bulbourethrales)
* External male genital organs:	* External male genital organs:
- Penis (Penis)	- Penis (Penis)
- Male urethra (Urethra masculina)	- Male urethra (Urethra masculina)
- Scrotum (Scrotum)	- Scrotum (Scrotum)
Female genital organs:	Female genital organs:
* Internal female genital organs	* Internal female genital organs
- Ovary (Ovarium)	- Ovary (Ovarium)
- Fallopian tube (Tuba uterina)	- Fallopian tube (Tuba uterina)
- Uterus (Uterus)	- Uterus (Uterus)
- Vagina (Vagina)	- Vagina (Vagina)
* External female genital organs:	* External female genital organs:
<ul> <li>Mons pubis (Mons pubis)</li> </ul>	- Mons pubis (Mons pubis)
- Vulva (Pudendum femininum)	- Vulva (Pudendum femininum)
- Clitoris (Clitoris)	- Clitoris (Clitoris)
- Bartholin (great) and small vestibular glands	- Bartholin (great) and small vestibular glands
(Glandulae vestibulares majores et minores)	(Glandulae vestibulares majores et minores)
	- Weekly exam (activity during practical class)

### <u>WEEK – 7</u>:

## THE NERVOUS SYSTEM (SYSTEMA NERVOSUM)

Teaching lectures (2 classes)	Practical classes (2 classes)
Functional parts of nervous system	Functional parts of nervous system
Morphological parts of nervous system	Morphological parts of nervous system
The central nervous system (Systema nervosum	The central nervous system (Systema nervosum
centrale)	centrale)
- Brain (Encephalon)	- Brain (Encephalon)
- Spinal cord (Medulla spinalis)	- Spinal cord (Medulla spinalis)
The peripheral nervous system (Systema nervosum	The peripheral nervous system (Systema nervosum
perifericum)	perifericum)
- The cranial nerves (Nervi craniales)	- The cranial nerves (Nervi craniales)
- The spinal nerves (Nervi spinales)	- The spinal nerves (Nervi spinales)
- Ganglia (Ganglia)	- Ganglia (Ganglia)
The structure (tissue) of the central nervous system	The structure (tissue) of the central nervous system
- Spinal cord (Medulla spinalis)	- Spinal cord (Medulla spinalis)
- Medulla oblongata (Medulla oblongata)	- Medulla oblongata (Medulla oblongata)

- Pons (Pons)
- Mid brain (Mesencephalon)
- Cerebellum (Cerebellum)
- Diencephalon (Diencephalon)
- Cerebrum (Telencephalon)
- Limbic system
- Pathways of central nervous system
- Motor pathways
- Sensitive pathways
- Meninges

Brain blood vessels

- Pons (Pons)
- Mid brain (Mesencephalon)
- Cerebellum (Cerebellum)
- Diencephalon (Diencephalon)
- Cerebrum (Telencephalon)
- Limbic system
- Pathways of central nervous system
- Motor pathways
- Sensitive pathways
- Meninges
- Brain blood vessels

- Weekly exam (activity during practical class)

## <u>WEEK – 8</u>:

## THE ENDOCRINE SYSTEM (SYSTEMA ENDOCRINUM) SENSORY ORGANS (ORGANA SENSORIA)

Teaching lectures (2 classes)	Practical classes (2 classes)
Pituitary gland (Hypophysis cerebri)	Pituitary gland (Hypophysis cerebri)
Pineal gland (Epiphysis cerebri)	Pineal gland (Epiphysis cerebri)
Thyroid gland (Glandula thyroidea)	Thyroid gland (Glandula thyroidea)
Parathyroid glands (Glandullae parathyroideae)	Parathyroid glands (Glandullae parathyroideae)
Suprarenal glands (Glandullae suprarenales)	Suprarenal glands (Glandullae suprarenales)
Endocrine part of pancreas (Langerhansova ostrvca)	Endocrine part of pancreas (Langerhansova ostrvca)
Diffuse neuroendocrine system	Diffuse neuroendocrine system
Eye (Organum visus s. Oculus)	Eye (Organum visus s. Oculus)
- Globe of the eye (Bulbus oculi)	- Globe of the eye (Bulbus oculi)
- Optic nerve (N. Opticus)	- Optic nerve (N. Opticus)
- Accessory organs of the eye (Organa oculi	- Accessory organs of the eye (Organa oculi
accessoria)	accessoria)
Ear (Organum vestibulocochleare)	Ear (Organum vestibulocochleare)
- External ear (Auris externa)	- External ear (Auris externa)
- Middle ear (Auris media)	- Middle ear (Auris media)
- Internal ear (Auris interna)	- Internal ear (Auris interna)
Olfactory organ (Organum olfactorium)	Olfactory organ (Organum olfactorium)
Taste organ (Organum gustatorium)	Taste organ (Organum gustatorium)
Sensory pathways	Sensory pathways
	- Weekly exam (activity during practical class)

# THE SECOND MODULE: Tissues and organs

## **WEEK – 9**:

Teaching lectures (1,5 hours)	Labs (1,5 hours)
<ul> <li>Epithelial tissue: Basic characteristics of the epithelial tissue. Polarity of the epithelial cells and apical cell membrane differentiations. Basement membrane. Cellular junctions. Classification of the epithelial tissue. Covering and glandular epithelia.</li> <li>Skin: Structure and cell types of the epidermis. Cytological characteristics of the keratinization. Dermis and hypodermis. Hair. Sweat glands. Nail.</li> </ul>	Covering epithelium: squamous, cuboidal, columnar, pseudostratified columnar. Stratified epithelium: stratified non-keratinized, stratified keratinized, transistional, glandular epithelium. Skin: epidermis, dermis, hypodermis. Hair, sebacous and sweat glands, nail structure.

### **EPITHELIAL TISSUE. SKIN**

#### **Student Learning Outcomes:**

- Understand the microscopic aperance and characteristics of the epithelial tissue
- Learn the basic terms and characteristics of the glandular epithelium
- Know the structure of the skin and appendages
- Understand the cell junctions and their structure

## **Student Learning Outcomes:**

- Learn epithelial tissue classification
- Understand the types, build and ultrastructural features of the exocrine and endokrine glands
- Recognize the histology of the skin and appendages

#### **WEEK – 10**:

## CONNECTIVE TISSUE. BLOOD AND HEMATOPOIESIS

	-
Teaching lectures (1,5 hours)	Labs (1,5 hours)
<ul> <li>Connective tissue: Basic characteristics. Connective tissue (CT) cells and extracellular matrix. Embryonic connective tissue types. Adult connective tissue types. Cartilage, structure and types. Structure of the cortical and trabecular bone tissue, woven and lamellar bone. Bone cells and extracellular matrix composition.</li> <li>Blood and hematopoiesis: Bone marrow structure. STEM cells and hematopoiesis. Red and yellow bone marrow. Erithrocytes, leukocytes, platelets. Life cycle of blood cells.</li> <li>Student Learning Outcomes:</li> <li> <ul> <li>Learn the types of the connective tissue cells, fibers and ground substance.</li> <li>Get to know classification of the connective tissues.</li> <li>Acquire the background of the general characteristics and basic structure of the cartilage tissue types.</li> <li>Learn the cell types and basic microscopic unit of the bone.</li> <li>Identify the stages of the blood cells development and know the basic cytological characteristics of various blood cell types</li> <li>Undestand the composition of the blood</li> </ul> </li> </ul>	<ul> <li>Mesenchyme and mucoid CT. Areaolar connective tissue (CT), tendon. Reticular and adipose CT. Cartilage: hyaline, elastic and fibrous. Bone tissue: Decalcified and grinded bone. Blood elements: Blood smear. Leukocyte count</li> <li>Student Learning Outcomes: <ul> <li>Get to know the microscopic morphology of the embryonic and connective tissue proper</li> <li>Understand histological characteristics of the supportive connective tissues</li> <li>Recognize the morphology of the blood cells</li> </ul> </li> </ul>

# <u>WEEK – 11:</u>

MUSCLE AND	NERVOUS TISSU	E. NERVOUS SYSTEM

Teaching lectures (1,5 hours)	Labs (1,5 hours)	
<ul> <li>Muscle tissue: Microscopic structure of the striated, heart and smooth muscle. Myofibrils and myofilaments.</li> <li>Nervous tissue: Neuron structure. Synapses. Glial cells. Nervous fibers and peripheral nerve endings.</li> <li>Nervous system: Basic histological characteristics of the nervous system. Microscopic structure of the cerebrum and cerebellum. Spinal cord. Peripheral and autonomous nervous system.</li> <li>Student Learning Outcomes: <ul> <li>Understand the histological features of the muscle tissue</li> <li>Learn the role, location and basic function of the various muscle cell types.</li> <li>Understand the basic build of the nervous tissue.</li> <li>Know the cytological characteristics of the nervous tissue cells.</li> <li>Get to know the layered organization of the cerebrum, cerebellum and spinal cord.</li> <li>Understand the microscopic features of the nervous tissue cells.</li> </ul> </li> </ul>	<ul> <li>Muscle tissue: Striated, heart and smooth muscle Nervous tissue: Neuron, Nissl bodies, nerve fibers, myelin sheath.</li> <li>Nervous system: Cerebrum, cerebellum and spinal cord.</li> <li>Student Learning Outcomes: <ul> <li>Understand the histological features of the various muscle tissues, similarities and differencies.</li> <li>Recognize the structure of the nerve cell as well as peripheral nerv fiber.</li> </ul> </li> <li>Get to know the layered organization of the major parts of the central nervous system.</li> </ul>	

# <u>WEEK – 12</u>:

# DIGESTIVE SYSTEM. LIVER, PANCREAS AND GALL BLLADER

Teaching lectures (1,5 hours)	Labs (1,5 hours)	
<b>Digestive tract:</b> General histological characteristics of the gastrointestinal tract and regional differences. Oral cavity, tongue, tooth. Esophagus, stomach, small and large intestine. Cytological features of the epithelial cells in the digestive tract. <b>Salivary glands:</b> Acini and ducts, classification of the salivatory glands. Liver, bile ducts, pancreas: General microsopic structure of the liver. Cytological features of the hepatocytes, Kupffer cells and stelate cells. Histology of the gall bladder. Microscopic	<ul> <li>Lip, tongue, tooth. Esophagus, cardia, stomach fundus and body, gastric glands, pylorus, small intestine, large intestine, appendix.</li> <li>Salivary glands.</li> <li>Pancreas (exocrine and endocrine).</li> <li>Liver, gall bladder.</li> </ul>	
<ul> <li>organization of the endocrine and exocrine pancreas.</li> <li>Student Learning Outcomes: <ul> <li>Get to know general histological organization of the digestive tract</li> <li>Understand the microscopic features of oral cavity content.</li> </ul> </li> </ul>	<ul> <li>Understand the general histological organization of digestive tract</li> <li>Learn the microscopic characteristics of the oral cavity elements</li> <li>Get to know histologic features and reginal differences of the stomach</li> <li>Understand the most important</li> </ul>	
• Learn the structure of the esophagus, stomach, small and large intestine.	<ul><li>microscopic features of the gut wall</li><li>Know the appearance of the salivary</li></ul>	

- Understand the structure of the salivary glands.
- Learn the histological structure of the liver and gall bladder.
- Know the microscopic characteristics of the exocrine and endocrine pancreas.

#### glands

• Identify and understand the structure of the liver and gall bladder.

## <u>WEEK – 13</u>:

## CIRCULATORY SYSTEM. IMMUNE SYSTEM. ENDOCRINE SYSTEM.

Teaching lectures (1,5 hours)	Labs (1,5 hours)
<ul> <li>Circulatory system: Basics of the microscopic organization. Heart. Structure of the blood vessels. Elastic and muscular arteries, microcirculation. Veins. Endothelium. Lymph vessels.</li> <li>Immune system: Antigens, epitopes, antibodies, MHC complex. Lymphocytes and antigen-presenting cells. Primary and secondary lymph organs. Thymus, spleen, lymph node, tonsils. Gut-associated lymphoid tissue.</li> <li>Endocrine system: Histology and cytology of the pituitary gland, epiphysis, thyroid, parathyroid and suprarenal glands. Diffuse neuroendocrine system (DNES).</li> <li>Student Learning Outcomes: <ul> <li>Get to know the general build plan of the heart and blood vessels</li> <li>Learn the detail structure of the arteries, veins and capillaries</li> <li>Acquire the general features of the immune system</li> <li>Understand the structure of the lymphatic organs</li> <li>Know the detail microscopic organization of the endocrine glands</li> </ul> </li> </ul>	<ul> <li>Heart. Blood vessels.</li> <li>Lymphatic organs. Lymph follicle, lymph node, tonsils, spleen, thymus.</li> <li>Endocrine glands: Pituitary gland, epiphysis, thyroid, parathyroid and suprarenal glands.</li> <li>Student Learning Outcomes: <ul> <li>Recognize the histologic features of the heart and blood vessels</li> <li>Acquire the general features of the immune system</li> <li>Identify the structural elements of the endocrine glands</li> </ul> </li> </ul>

## **WEEK – 14**:

### THE URINARY SYSTEM. MALE AND FEMALE GENITAL SYSTEM

Teaching lectures (1,5 hours)	Labs (1,5 hours)
Male reproductive system: Histological organization of	Male reproductive system: Testicle, epididymis,
the testes. Seminiferous epithelium. Sertoli cells.	Vas deferens. Seminal vesicle, prostate, penis.
Interstitium and Leydig cells. Blood-testis barrier.	Female reproductive system: Ovary, fallopian
Straight tubules and rete testis. Efferent duct and	tube, uterus, vagina – histologic structure.
epididymis. Vas deferens. Accessory glands and penis.	Breast.
Female reproductive system: Histological organization	Kidney. Renal corpuscle. Glomerulus. Ureter,

of the ovary. Follicle maturation. Corpus luteum. Microscopic structure of the fallopian tube. Uterus: endometrium, myometrium, cyclic changes. Histology of the cervix, vagina and outer genital organs. Breast. **Urinary system:** Histological organization of the kidney – cortex and medulla. Structure of the nephron and collecting ducts. Juxtaglomerular apparatus. Ureter and urethra.

#### **Student Learning Outcomes:**

- Learn the microscopic structure of the parts of male reproductive system.
- Understand the sperm cell features
- Learn the microscopic structure of the parts of the female reproductive system.
- Understand the role and build of the breast
- Learn the microscopic structure of the parts of urinary system.
- Understand the structure and the function of the nephron
- Know the histologic features of the urinary ducts and the bladder.

urinary bladder.

#### **Student Learning Outcomes:**

- Know the details of the histological structure of the testis and ducts.
- Know the details of the histological structure of the female reproductive system parts.
- Identify the microscopic feature of the ovary
- Recognize the breast histology
- Know the details of the histological structure of the kidney, nephron and the wall of the urinary ducts.

## <u>WEEK – 15</u>:

## **RESPIRATORY SYSTEM. SENSES**

ttis, trachea. Lungs: bronchi, bronchiole, i. Car.
nt Learning Outcomes: Identify the general characteristics of the respiratory ducts. Understand the structure of the eye. Understand the structure of the ear.
t T

# LECTURES AND PRACTICAL CLASSES

недеља	тип	назив методске јединице	наставник
1	L	Introduction in human anatomy. The locomotor system – osteology and arthrology.	Prof. dr Ivana Živanović-Mačužić
1	Р	The locomotor system – osteology and arthrology.	Prof. dr Ivana Živanović-Mačužić dr Kristijan Jovanović
2	L	The locomotor system – muscles.	Prof. dr Maja Vulović
2	Р	The locomotor system – muscles.	Prof. dr Maja Vulović dr Kristijan Jovanović
3	L	The respiratory system (systema respiratorium)	Ass. Prof. dr Predrag Sazdanović
3	Р	The respiratory system (systema respiratorium)	Ass. Prof. dr Predrag Sazdanović Associate dr Ivona Banković
4	L	The cardiovascular system (systema cardiovasculare)	Prof. dr Ivana Živanović-Mačužić
4	Р	The cardiovascular system (systema cardiovasculare)	Prof. dr Ivana Živanović-Mačužić dr Melanija Tepavčevć
5	L	The digestive system (apparatus digestorius)	Prof. dr Maja Vulović
5	Р	The digestive system (apparatus digestorius)	Prof. Maja Vulović dr Miloš Stepović
6	L	Urinary system (systema urinaria) Male and female genital organs (systema genitalia masculina et feminina)	Ass. Prof. dr Predrag Sazdanović
6	Р	Urinary system (systema urinaria) Male and female genital organs (systema genitalia masculina et feminina)	Ass. Prof. dr Predrag Sazdanović dr Melanija Tepavčević
7	L	The nervous system (systema nervosum)	Prof. dr Ivana Živanović-Mačužić
7	Р	The nervous system (systema nervosum)	Prof. dr Ivana Živanović-Mačužić dr Kristijan Jovanović
8	L	The endocrine system. (sysтемa endocrinum). Sensory organs (organa sensoria)	Prof. dr Maja Vulović
8	Р	The endocrine system. (sysтемa endocrinum). Sensory organs (organa sensoria)	Prof. dr Maja Vulović dr Milos Stepović

# LECTURES AND PRACTICAL CLASSES

недеља	тип	назив методске јединице	наставник
9	L	Epithelial tissue. Skin	Prof dr Zoran Milosavljević
9	Р	Epithelial tissue. Skin	Prof. dr Irena Tanasković Assoc. Prof dr Jelena Milovanović associate dr Vesna Rosić
10	L	Connective tissue. Blood and hematopoiesis	Assoc. Prof Nemanja Jovičić
10	Р	Connective tissue. Blood and hematopoiesis.	Assoc. Prof. Maja Sazdanović Asst. Prof. Marina Miletić Kovačević
11	L	Muscle and nervous tissue. Nervous system	Prof dr Zoran Milosavljević
11	Р	Muscle and nervous tissue. Nervous system	Assoc. Prof dr Jelena Milovanović Prof dr Zoran Milosavljević
12	L	Digestive system. Liver, pancreas and gall bllader	Assoc. Prof Nemanja Jovičić
12	Р	Digestive system. Liver, pancreas and gall bllader.	Assoc. Prof Nemanja Jovičić Asst. Prof. Marina Miletić Kovačević
13	L	Circulatory system. Immune system. Endocrine system.	Prof dr Zoran Milosavljević
13	Р	Circulatory system. Immune system. Endocrine system.	Assoc. Prof. Maja Sazdanović Asst. Prof. Marina Miletić Kovačević associate dr Vesna Rosić
14	L	The urinary system. Male and female genital system	Assoc. Prof Nemanja Jovičić
14	Р	The urinary system. Male and female genital system.	Prof dr Zoran Milosavljević Assoc. Prof. Maja Sazdanović
15	L	Respiratory system. Senses	Prof dr Zoran Milosavljević
15	Р	Respiratory system. Senses	Assoc. Prof Nemanja Jovičić Asst. Prof. Marina Miletić Kovačević Acc. associate dr Vesna Rosić